This file was downloaded from the institutional repository AURA – <u>http://brage.bibsys.no/uia</u>

Classification of the lesions observed in female genital schistosomiasis

## Eyrun F. Kjetland, Hanne M. Norseth, Myra Taylor, Kristine Lillebø, Elisabeth Kleppa, Sigve D. Holmen, Asmeret Andebirhan, Tsion H. Yohannes, Svein G. Gundersen, Birgitte J. Vennervald, Jayanthilall Bagratee, Mathias Onsrud, Peter D.C. Leutscher

This is the author's version of an article published in the journal: International Journal of Gynecology and Obstetrics, 2014, 127(3), 227-228 doi: 10.1016/j.ijgo.2014.07.014

## International Journal of Gynecology and Obstetrics 127 (2014) 227-228

SPECIAL COMMUNICATION

Classification of the lesions observed in female genital schistosomiasis

Eyrun F. Kjetland<sup>a,b,</sup>, Hanne M. Norseth<sup>a,c</sup>, Myra Taylor<sup>b</sup>, Kristine Lillebø<sup>a,c</sup>, Elisabeth Kleppa<sup>a,c</sup>, Sigve D. Holmen<sup>a,c</sup>, Asmeret Andebirhan<sup>d</sup>, Tsion H. Yohannes<sup>e</sup>, Svein G. Gundersen<sup>f,g</sup>, Birgitte J. Vennervald<sup>h</sup>, Jayanthilall Bagratee<sup>i</sup>, Mathias Onsrud<sup>j</sup>, Peter D.C. Leutscher<sup>k</sup>

<sup>a</sup> Department of Infectious Diseases, Norwegian Centre for Imported and Tropical Diseases, Oslo University Hospital, Oslo, Norway
<sup>b</sup> Discipline of Public Health Medicine, Nelson R. Mandela School of Medicine, College of Health Sciences, University of KwaZulu-Natal, Durban, South Africa
<sup>c</sup> Faculty of Medicine, University of Oslo, Oslo, Norway
<sup>d</sup> Ayder Referral Hospital, College of Health Sciences, Mekelle University, Ethiopia
<sup>e</sup> Gondar University School of Medicine, Gondar, Ethiopia
<sup>f</sup> Research Department, Sorlandet Hospital HF, Kristiansand, Norway
<sup>g</sup> Institute for Development Studies, University of Agder, Kristiansand, Norway
<sup>h</sup> Section for Parasitology and Aquatic Diseases, Faculty of Health and Medical Sciences, University of Copenhagen, Denmark
<sup>i</sup> Discipline of Obstetrics and Gynecology, Nelson R. Mandela School of Medicine, College of Health Sciences, University of KwaZulu-Natal, Durban, South Africa
<sup>j</sup> Department of Gynecology, Oslo University Hospital, Oslo, Norway
<sup>k</sup> Department of Infectious Diseases, Aarhus University Hospital/Skejby, Aarhus, Denmark

*Keywords:* Classification Female genital schistosomiasis Lesions Rubbery papules Sandy patches Schistosomiasis is a waterborne parasitic disease. In 2012, at least 249 million people required treatment to prevent morbidity, while 42 million were reported to have received treatment [1]. Studies have demonstrated that urogenital schistosomiasis is a common manifestation in areas where the species Schistosoma haematobium is endemic [2,3]. In these areas, infection in humans is caused by contact with infested water. Once inside the body, the parasites continue to lay eggs over their life-span, potentially for decades after exposure. These eggs may be deposited in the urogenital organs or may be excreted in urine.

The symptoms of female genital schistosomiasis can mimic sexually transmitted infections, with contact bleeding, and discharge [3]. Lesions caused by the disease may be similar in genital mucosa and the urinary bladder. Viable and non-viable schistosome eggs can cause an immune response in tissue, interrupted epithelium, and friable, abnormal blood vessels [1]. As a consequence of the broken mucosal barrier and the vas- cular and immunological changes, genital S. haematobium infection may be a risk factor for HIV transmission [3,4]. Cross-sectional studies have found a significantly higher prevalence of HIV in women with female genital schistosomiasis compared to those without the disease [4,5]. Furthermore, female genital schistosomiasis may increase the risk of HPV infection and persistence, infertility, and dyspareunia [3]. Regard- ing diagnosis, biopsies may pose an iatrogenic risk of HIV transmission in HIV-endemic areas and should be avoided if possible [3]. Urine sample diagnostics are not sensitive for female genital schistosomiasis and those infected do not necessarily excrete the eggs of S. haematobium in their urine.

Consensus meetings held in Copenhagen, Denmark on October 30, 2010 (60 participants) and in Durban, South Africa on January 18, 2013 (13 participants) considered clinical (intravaginal) and laboratory results from all of the African studies reporting on female genital schistosomiasis. Vulval findings were not discussed owing to lack of cases or insufficient data from the community-based studies [3].

The experts agreed that, in patients from S. haematobium endemic areas, one of three mucosal colposcopic findings, together or separately, may serve as adequate diagnosis for female genital schistosomiasis (Fig. 1): sandy patches appearing as single or clustered grains (A); homogenous, yellow areas (B); or rubbery papules (C). Abnormal blood vessels (D) are often seen concurrently. All findings may be present in the same patient. The findings are neither restricted to the transformation zone nor enhanced by acetic acid application. In research the clinical finding should be supported by one positive laboratory analysis for schistosomiasis. The consensus meetings concluded that the diagnosis of female genital schistosomiasis should be based on visual or Kjetland, Classification 2014 3 / 5

colposcopic inspection for the presence of lesions.

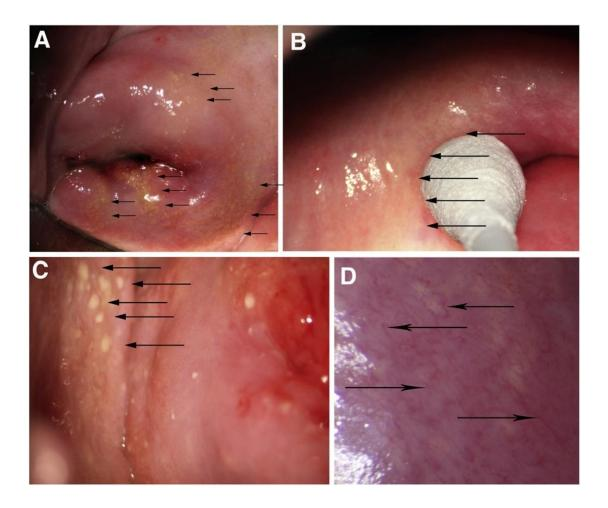

Fig. 1. Mucosal colposcopic findings to diagnose female genital schistosomiasis. (A) Grainy sandy patches appearing as single grains and clusters of grains extensively distributed. Arrows point to examples of the yellow grains portrayed on the cervix and the anterior and left fornices. (B) Homogenous sandy patch on the cervix. (C) Rubbery papules on the cervix and the right fornix (arrows). (D) Abnormal blood vessels, in this case extensive distribution outside the transformation zone; arrows point to examples. Mottled yellowish areas can be seen in the background. These are deep grains that would be visualized by micro-focusing, but are not in focus here.

## Acknowledgments

The research leading to these results received funding from the European Research Council under the European Union's Seventh Framework Programme (FP7/2007-2013) ERC Grant agreement no. PIRSES- GA-2010-269245; the University of Copenhagen with the support from the Bill and Melinda Gates Foundation, Grant no. OPPGH5344; and South-Eastern Norway Regional Health Authority, Grant no. 2011073.

Conflict of interest

The authors have no conflicts of interest.

## References

[1] WorldHealthOrganization.Schistosomiasis.FactsheetNumber115.UpdatedFebruary 2014. http://www.who.int/mediacentre/factsheets/fs115/en/.

[2] Swai B, Poggensee G, Mtweve S, Krantz I. Female genital schistosomiasis as an evidence of a neglected cause for reproductive ill-health: a retrospective histopathological study from Tanzania. BMC Infect Dis 2006;6:134.

[3] Kjetland EF, Leutscher PD, Ndhlovu PD. A review of female genital schistosomiasis. Trends Parasitol 2012;28(2):58–65.

[4] Downs JA, Mguta C, Kaatano GM, Mitchell KB, Bang H, Simplice H, et al. Urogenital schistosomiasis in women of reproductive age in Tanzania's Lake Victoria region. Am J Trop Med Hyg 2011;84(3):364–9.

[5] Kjetland EF, Ndhlovu PD, Gomo E, Mduluza T, Midzi N, Gwanzura L, et al. Association between genital schistosomiasis and HIV in rural Zimbabwean women. AIDS 2006; 20(4):593–600.